

## Southern Forests Medical Centre

PO Box 1330  
4 Lock Street  
Manjimup WA 6258

Telephone: (08) 9777 2293 | Fax: (08) 9777 2407



10/10/2023

Miss Rebel Ward  
Movement Wellness Hub  
5 Prichard Street  
Manjimup. 6258  
Phone: 0447 670 410  
Fax:  
Email: rebel.adelle@gmail.com

re. **Mrs Pamela June Tink**  
**63 Springdale Road**  
**Manjimup 6258**  
**DOB: 17/06/1944    Medicare: 6050750949**  
**Phone: 9771 2026**

Dear Rebel,

Thank you for seeing Pamela Tink for an opinion and management. MsTink is a lovely 79 year old woman who I am hoping you can see for 5 sessions on her TCA to assist with management of rotator cuff injury and restricted movement. She has tears to supraspinatus, biceps and has osteoarthritis. I greatly appreciate your assistand with management.

### Past Medical History:

Arthritis  
Asthma  
Hypercholesterolaemia  
Hypertension

15/10/2021    Type 2 Diabetes Mellitus  
29/07/2022    Nodule - lung

Yours faithfully,

A handwritten signature in black ink, appearing to read 'Kayla Mizzi', is written over a light blue circular background element.

Dr Kayla Mizzi  
MBBS, FRACGP  
5248193F

DR KAYLA MIZZI  
4 LOCK STREET  
MANJIMUP WA 6258  
PH: 9777 2293  
PN: 5248193F

# GP Management Plan Review – (Item 732)



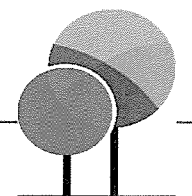

<b>Patient Name:</b>	Pamela Türk	<b>DOB:</b>	17/6/1944
<b>Doctor:</b>	Kayla Mizz		

<b>Height</b>	146	<b>Weight</b>	70	<b>BMI</b>	32.8	<b>BP</b>	147/72	<b>Pulse</b>	88	<b>HbA1c</b>	6.4% (21/8/23)
---------------	-----	---------------	----	------------	------	-----------	--------	--------------	----	--------------	----------------

## Patient Consent:

Explanation of the review process given?	<u>Yes</u>	No
Patient consent for the review given?	<u>Yes</u>	No
Date consent was given:	10/10/23	

## Previous GP Management Plans:

Has the patient had a previous GP Management Plan?	<u>Yes</u>
Date of last GP Management Plan (if known):	24 / 3 / 23
Last GP Management Plan provided by Doctor:	P. Wutchak.

## Review of previous GP Management Plan goals:

Goals:	Have goals been met:	Further actions required:
Manage pain	Not met	physio
Diabetes management	Partially	medications

Is a revised (new) GP Management Plan (721) required?	Yes	<u>No</u>
Review of GP Management Plan goals discussed with patient?	<u>Yes</u>	No
Copies of the review sent to providers involved in the plan?	<u>Yes</u>	No

<b>Next Review Date:</b>	10 / 01 / 24
--------------------------	--------------

**DOCTORS SIGNATURE:** 

**Date:** 10 / 10 / 23

# Team Care Arrangement REVIEW - (Item 732)



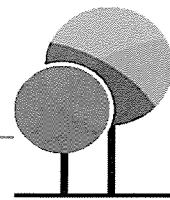

<b>Patient Name:</b>	Pamela Turk	<b>DOB:</b>	17/6/1944
<b>Doctor:</b>	Kayla Muzzi		

<b>Height</b>	146	<b>Weight</b>	70	<b>BMI</b>	32.8	<b>BP</b>	147/72	<b>Pulse</b>	88	<b>HbA1c</b>	6.4% (21/8/23)
---------------	-----	---------------	----	------------	------	-----------	--------	--------------	----	--------------	----------------

## Review of Team Care Arrangement Goals:

Goals:	Have goals been met:	Further actions required:
Pain management	Not met	Physio, medications.
Diabetes management	Partially	Medications

Questions	Yes	No
Is a revised (new) Team Care Arrangement (item 723) required?		✓
Review of a Team Care Arrangement discussed with patient?	✓	
Copies of Team Care Arrangement Review given to patient and relevant providers?	✓	

<b>Next Review Date:</b>	10 / 01 / 24
--------------------------	--------------

PRIVATE CLINICIAN NO EPC		PRIVATE CLINICIAN WITH EPC		WDH – COMMUNITY SERVICES	
Optometrist - Specsavers	✓	Podiatrist – Geoff Dickson		Dietician	
Pharmacist - Ambassadors		Physiotherapist – Michael Christofis		Podiatrist	
Pharmacist – Terry White Chemmart		Chiropractor – Warren District		Physiotherapy	
Desmond Program		Audiologist – Iain Summerlin		Social Worker	
Diabetes Educator – Silver Chain		COMMUNITY		Occupational Therapy	
Glynis Purkiss				Speech Pathology	
Cardiologist – Heartcare/ Genesis		GP Down South - Exercise Physiologist		Continence Nurse	
Physio - Rebel Ward	5	GP Down South - Dietitian (separate GPDS referral to be completed)		Asthma Educator	
		Phy		Palliative Care Nurse	
				Cancer support Nurse	
				Child Development Nurse	

**DOCTORS SIGNATURE:** 

**Date:** 10 / 10 / 23

Apex Radiology

MANJIMUP HEALTH SERVICE  
PO BOX 179, HOSPITAL AVENUE  
MANJIMUP  
Phone: 97725120 Fax: 08-97770307



Recipient:

Dr KAYLA MIZZI  
4 LOCK STREET  
MANJIMUP WA 6258

Patient:

Mrs Pamela Tink  
63 SPRINGDALE ROAD  
MANJIMUP

Reference: 9893711  
Visit Date: 28 August 2023  
Referred By: Dr Kayla Mizzi

Date of Birth: 17 June 1944  
UR: E6108161

US RIGHT SHOULDER OR UPPER ARM

Examination:

Ultrasound Shoulder

Clinical Indication:  
Additional Information:  
Scan Quality:  
Side:

Right shoulder pain.  
See recent XRays  
Satisfactory  
Right

Supraspinatus Tendon (SST):  
Long head of Biceps Tendon:

Complete rupture  
Complete rupture, with 'Popeye' deformity of the muscle belly

Long head of Biceps Tendon Sheath:  
Subscapularis Tendon:

Fluid in sheath  
There is a full thickness tear at the insertion, and multiple calcification closer to the muscle belly

Infraspinatus Tendon:

There are some intact fibres but there is also a full thickness tear 9mm wide

Subacromial Bursa (SAB):  
Coracoacromial Lig (CALIG):  
Posterior Labrum:  
Spinoglenoid Notch:  
AC Joint:

Moderately distended with fluid  
Intact  
No cysts or mass identified  
No cysts or mass identified  
Mild OA

Dynamic Assessment

Abduction:  
External Rotation:  
Forward Flexion:

Severely restricted  
Unrestricted  
Severely restricted

Comment:

Complete rupture of supraspinatus and long head of biceps. There is associated bursitis. Full thickness tears of infraspinatus and subscapularis. There is mild OA involving the AC joint.

Sonographer Name: Alison Stock

Mrs Pamela Tink  
DOB: 17 June 1944  
UR: E6108161  
Reference: MANJ-9893711  
Service Date: 28 August 2023

Electronically Validated By  
**DR MARK BENSON**

*Doctors and Referrers only: To contact the Radiologist to discuss the clinical findings of this report, please call 1300 668 957 during business hours or write to [rispacs@apexrad.com.au](mailto:rispacs@apexrad.com.au).*

*NOTE: Contents of this message and any attachments are confidential and intended solely for the addressee(s) named in this message. If you are not the intended recipient of this message, or this message has been sent to you in error, please immediately alert the sender by fax/phone and then destroy this message and its attachments.*