

Dr. Amit Gupta

MD (Med.) DM (Cardio) FESC
Reg. No. PMC 39963
Senior Interventional Cardiologist

Former Consultant - Max Hospital, Mohali
Visiting Consultant - Fortis Hospital, Mohali



Dr. Suchita Gupta

M.B.B.S., MD
Reg. No. PMC 39984
Family Physician / Pathologist

Former Consultant- Apollo Hospital, Ludhiana
Mukat Hospital, IVY Hospital, Mohali

17873 : Mr. GURPREET SINGH SAINI (47Y, Male) - 9417613417

Date : 03-May-2025

BP 104 / 71 mmHg Pulse 79 bpm Height 175 cm Weight 92 kg SPO2 98 % BMI 30.04 kg/cm²

Notes: WALKING 10000 STEPS DAILY WITHOUT SYMPTOMS. CLINICALLY STABLE AND IMPROVING FROM LAST 3 MONTHS AND IN NYHA CLASS 2(DYSYPNOEIC ONLY IN CLIMBING 2 FLIGHT OF STAIRS)

Complaints: SYMPTOMATICALLY BETTER

Diagnosis: HTN , CAD /POST PTCA + 3 DES (2021 AUSTRALIA) , ECG(24.10.24)- LBBB/QRSD 160/PR 151 , ECHO(24.10.24) - RWMA LAD TX/DILATED LV/DD1/EF 25-30% , ADV - CORONARY ANGIOGRAPHY/ EVALUATION FOR CRTD , INCIPIENT LVF , ECHO(28.01.25)- GHK/EF 30-32%/DD 2 , ECHO(03.05.25)- DILATED LV/EF 30-35%/DD 1/GHK MORE MARKED IN LAD TX

Rx

Medicine	Dosage	Timing - Freq. - Duration
1) CARCA 12.5 MG TABLET <i>Composition</i> : Carvedilol 12.5 mg <i>Timing</i> : 1 - After Food	1 - 0 - 1	After Food - Daily - 2 months
2) SEMITOR PLUS LS TABLET <i>Composition</i> : Spironolactone (25mg) + Torasemide (10mg) <i>Timing</i> : 1 - After Food	1/2 - 0 - 0	After Food - Daily - 2 months
3) VALENTAS 200 MG TABLET <i>Composition</i> : Sacubitril 97 MG + Valsartan 103 MG <i>Timing</i> : 1 - After Food	1 - 0 - 1	After Food - Daily - 2 months
4) ANGISPAN TR 2.6 MG TABLET <i>Composition</i> : Glyceryl trinitrate 2.6 MG <i>Timing</i> : 1 - After Food <i>Note</i> : 9.00 AM- 5.00 PM	1 - 0 - 1	After Food - Daily - 2 months
5) GLUXIT 10 MG TABLET <i>Composition</i> : Dapagliflozin 10mg <i>Timing</i> : 1 - After Food	1 - 0 - 0	After Food - Daily - 2 months
6) JUPIROS CV 20 MG TABLET <i>Composition</i> : Rosuvastatin 20 mg + Clopidogrel 75 mg <i>Timing</i> : 1 - After Food	0 - 0 - 1	After Food - Daily - 2 months

Advice: CORONARY ANGIOGRAPHY / EVALUATION FOR CRTD

Test Required:

NT Pro BNP

Next Appointment: 03-Jul-2025

It can fly as of now with
avoiding excessive mental or
physical strain.

Dr. AMIT GUPTA
MD, DM (Cardiology)
Consultant Cardiologist
Reg. No. PMC 39963

88 3788 4656

Centre 1 : SCO 210, Sector 117, Airport Road, TDI Mohali | Centre 2 : Bungalow # 120, Phase 3B-1, Mohali (Punjab)

+91 - 9478082657 | olivediagnostic@gmail.com | www.olivediagnostics.com

Dr. Amit Gupta

MD (Med.) DM (Cardio) FESC
Reg. No. PMC 39963
Senior Interventional Cardiologist

Former Consultant - Max Hospital, Mohali
Visiting Consultant - Fortis Hospital, Mohali



Dr. Suchita Gupta

M.B.B.S., MD
Reg. No. PMC 39984
Family Physician / Pathologist

Former Consultant- Apollo Hospital, Ludhiana
Mukat Hospital, IVY Hospital, Mohali

COLOR DOPPLER ECHOCARDIOGRAPHY

NAME: Gurpreet Singh Saini

AGE/Sex: 47/M

ID No: 030525B

REFERRING DIAGNOSIS :

DATE: 03.05.25

2-D imaging in PLAX, SAX and Apical views revealed dilated LV with global hypokinesia(more marked in LAD tx). RV normal in size with adequate contraction. Mitral valve is normal. No evidence of Mitral valve prolapse is seen. Aortic valve has three cusps and its opening is not restricted. Pulmonary valve is normal. Interatrial and interventricular septum are intact. No chamber hypertrophy. No intracardiac mass or thrombus is seen. No pericardial pathology is observed. Estimated LV ejection fraction is approximately 30-35%.

FINAL DIAGNOSIS :

Dilated LV

No regional wall motion abnormality. LVEF=30-35%

No significant regurgitation

Diastolic dysfunction Grade 1

No Clot ,Vegetation ,Pericardial effusion

Dr Amit Gupta
MD,DM (Cardiology)
Olive Heart Care Centre
Mohali

Patient Information

ID:	030525B		
Name:	GURPREET SINGH	Age:	47
Sex:	M		

Measurements

2D					
Ao/LA					
Ao Dm	3.11 cm	LA Dm	3.56 cm	LA/Ao	1.14
LA Vol(Diam)					
LA Dm ant-post	3.56 cm				

M					
Teichholz (M)					
IVSd	1.03 cm	LVIDd	6.01 cm	LVPWd	1.03 cm
IVSs	1.10 cm	LVIDs	4.99 cm	LVPWs	1.25 cm
EDV	180.92 cm³	ESV	117.51 cm³	SV	63.40 cm³
EF	35.05 %	FS	17.07 %	LV Mass-c	256.41 g

Doppler					
TDI					
MV E Vel.	57.24 cm/s	Sep E'	7.07 cm/s	Sep A'	9.01 cm/s
Sep S'	4.30 cm/s	E'/A'(S)	0.78	MV E/E'(S)	8.10
Aortic Valve					
AV Vmax	129.22 cm/s	AV PGmax	6.68 mmHg		
Pulmonary Valve					
PV Vmax	126.25 cm/s	PV PGmax	6.38 mmHg		
Mitral Valve					
MV E Vel.	57.24 cm/s	MV A Vel.	77.38 cm/s	E/A	0.74
MV Dec Time	246.85 ms	MV Dec Slope	2.36 m/s²	MV PHT	71.01 ms



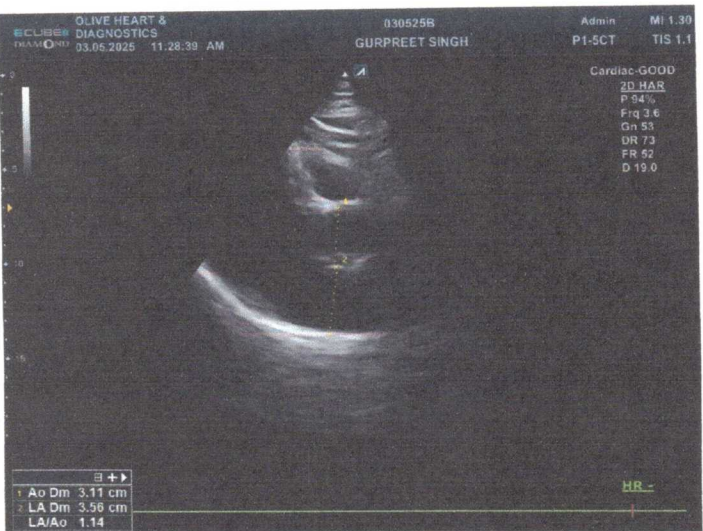

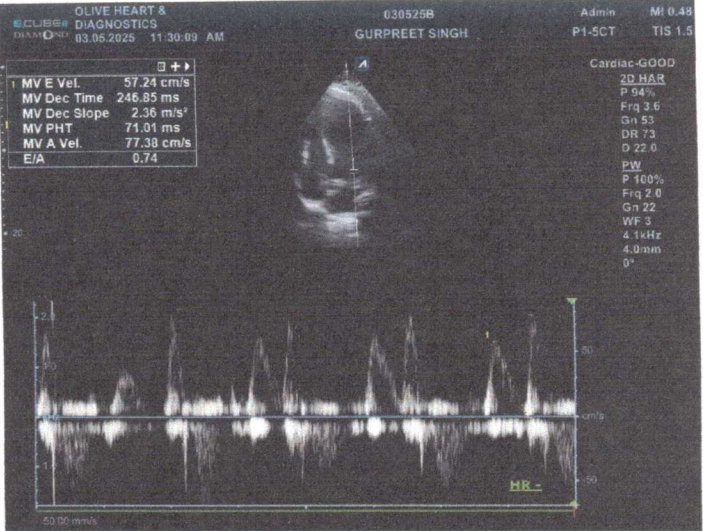

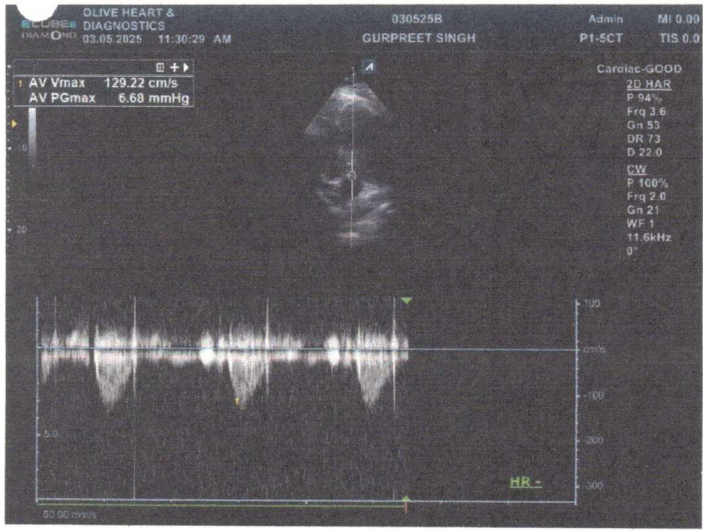

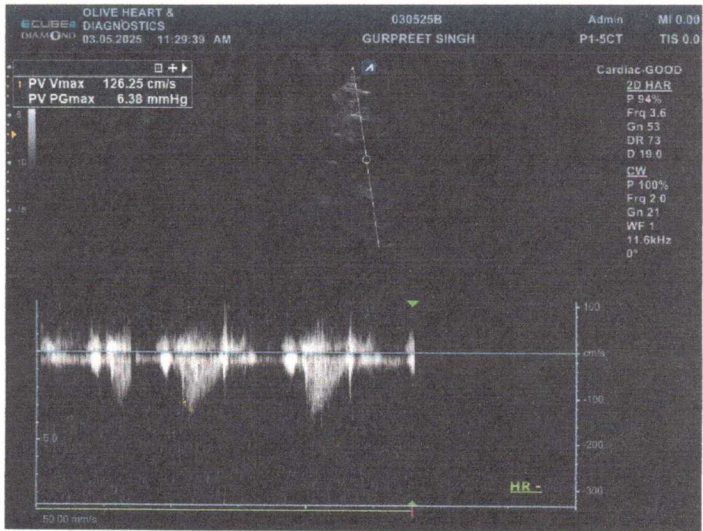

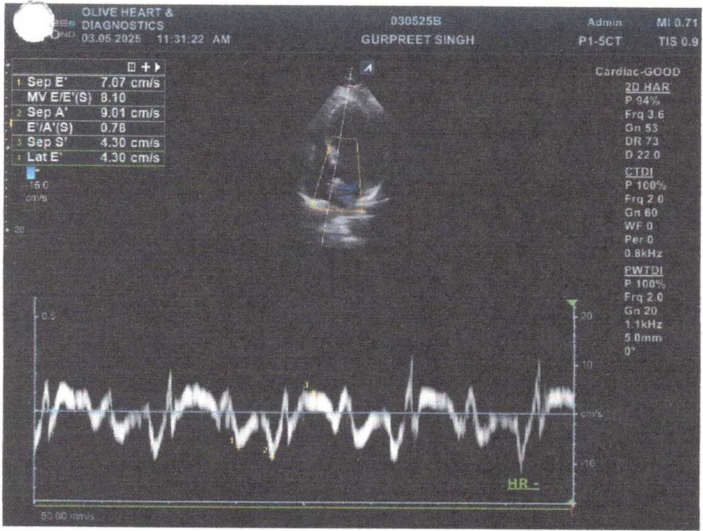

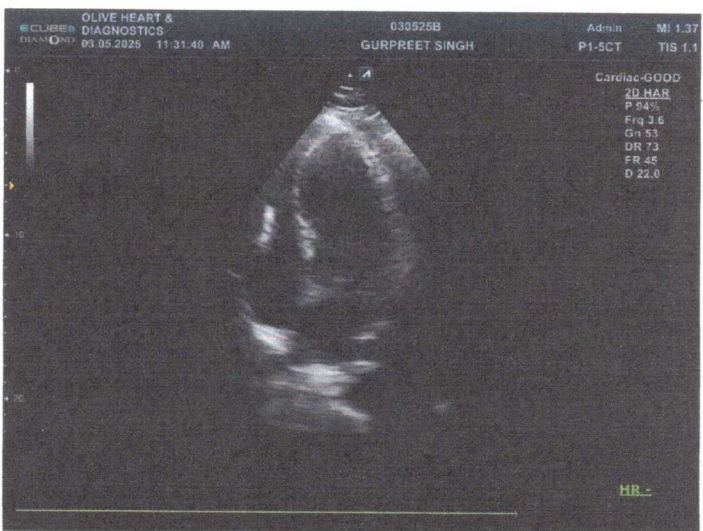

Dr. Amit Gupta

MD (Med), DM (Cardio), FESC
Reg. No. PMC 39963
Senior Interventional Cardiologist

Former Consultant - Max Hospital, Mohali
Visiting Consultant - Fortis Hospital, Mohali



Dr. Suchita Gupta

M.B.B.S., MD
Reg No. PMC 39984
Family Physician / Pathologist

Former Consultant - Apollo Hospital, Ludhiana
Mukat Hospital, IVY Hospital, Mohali

17873 : Mr. GURPREET SINGH SAINI (47Y, Male) - 9417613417

Date : 28-Jan-2025

BP 113 / 74 mmHg Pulse 74 bpm SPO2 96 %

Complaints: ASYMPTOMATIC FOR ROUTINE HEALTH CHECK

Diagnosis: HTN, CAD /POST PTCA + 3 DES (2021 AUSTRALIA), ECG(24.10.24)- LBBB/QRSD 160/PR 151, ECHO(24.10.24) - RWMA LAD TX/DILATED LV/DD1/EF 25-30%, ADV - CORONARY ANGIOGRAPHY, INCIPIENT LVF

Rx

Medicine	Dosage	Timing - Freq. - Duration
1) CARCA 12.5 MG TABLET Composition : Carvedilol 12.5 mg Timing : 1 - After Food	1 - 0 - 1/2	After Food - Daily - 2 months
2) SEMITOR PLUS LS TABLET Composition : Spironolactone (25mg) + Torasemide (10mg) Timing : 1 - After Food	1/2 - 0 - 0	After Food - Daily - 2 months
3) VALENTAS 200 MG TABLET Composition : Sacubitril 97 MG + Valsartan 103 MG Timing : 1 - After Food	1 - 0 - 1	After Food - Daily - 2 months
4) ANGISPAN TR 2.6 MG TABLET Composition : Glyceryl trinitrate 2.6 MG Timing : 1 - After Food Note : 9.00 AM- 5.00 PM	1 - 0 - 1	After Food - Daily - 2 months
5) GLUXIT 10 MG TABLET Composition : Dapagliflozin 10mg Timing : 1 - After Food	1 - 0 - 0	After Food - Daily - 2 months
6) LIPIPURE GOLD 40 MG TABLET Composition : Aspirin 75 mg + Clopidogrel 75 mg + Atorvastatin 40 mg Timing : 1 - After Food	0 - 0 - 1	After Food - Daily - 2 months
7) AMLONG 2.5MG TABLET Composition : Amlodipine 2.5 MG Timing : 1 - After Food	1 - 0 - 0	After Food - Daily - 2 months

Test Required:

Next Appointment: 28-Mar-2025

NT for BNP

3-5-2025

Bp-104/71

Pulse-79

Spo2-98%

WT-92kg

Ht-178cm

for report

Dr. Amit Gupta

88 37884656

Centre 1 : SCO 210, Sector 117, Airport Road, TDI Mohali

Centre 2 : Bungalow # 120, Phase 3B-1, Mohali, Punjab

APPOINTMENT +91- 9478082657



olivediagnostic@gmail.com



www.olivediagnostics.com

Dr. Amit Gupta

MD (Med), DM (Cardio), FESC

Reg. No. PMC 39963

Senior Interventional Cardiologist

Former Consultant - Max Hospital, Mohali
Visiting Consultant - Fortis Hospital, Mohali



Dr. Suchita Gupta

M.B.B.S., MD

Reg No. PMC 39984

Family Physician / Pathologist

Former Consultant - Apollo Hospital, Ludhiana
Mukat Hospital, IVY Hospital, Mohali

COLOR DOPPLER ECHOCARDIOGRAPHY

NAME: Gurpreet Singh

AGE/Sex: 47/M

ID No:280125Y

REFERRING DIAGNOSIS :

DATE:28.01.25

2-D imaging in PLAX, SAX and Apical views revealed dilated LV with global hypokinesia. RV normal in size with adequate contraction. Mitral valve is normal. No evidence of Mitral valve prolapse is seen. Aortic valve has three cusps and its opening is not restricted. Pulmonary valve is normal. Interatrial and interventricular septum are intact. No chamber hypertrophy. No intracardiac mass seen. No pericardial pathology is observed. Estimated LV ejection fraction is approximately 30-32%.

FINAL DIAGNOSIS :

Dilated LV

RWMA as described. LVEF=30-32%

No significant regurgitation

Diastolic dysfunction grade 2(E/E'=15)

No Clot ,Vegetation ,Pericardial effusion

Dr Amit Gupta
MD,DM (Cardiology)
Olive Heart Care Centre
Mohali

Centre 1 : SCO 210, Sector 117, Airport Road, TDI Mohali

Centre 2 : Bungalow # 120, Phase 3B-1, Mohali, Punjab

Print Date: 1/28/2025

APPOINTMENT

+91- 9478082657



olivediagnostic@gmail.com



www.olivediagnostics.com

Dr. Amit Gupta

MD (Med), DM (Cardio), FESC
Reg. No. PMC 39963
Senior Interventional Cardiologist

Former Consultant - Max Hospital, Mohali
Visiting Consultant - Fortis Hospital, Mohali



Dr. Suchita Gupta

M.B.B.S., MD
Reg No. PMC 39984
Family Physician / Pathologist

Former Consultant - Apollo Hospital, Ludhiana
Mukat Hospital, IVY Hospital, Mohali

Name **GURPREET SINGH**

Patient Id **280125Y**

Sex **Male**

Date **28/01/2025**



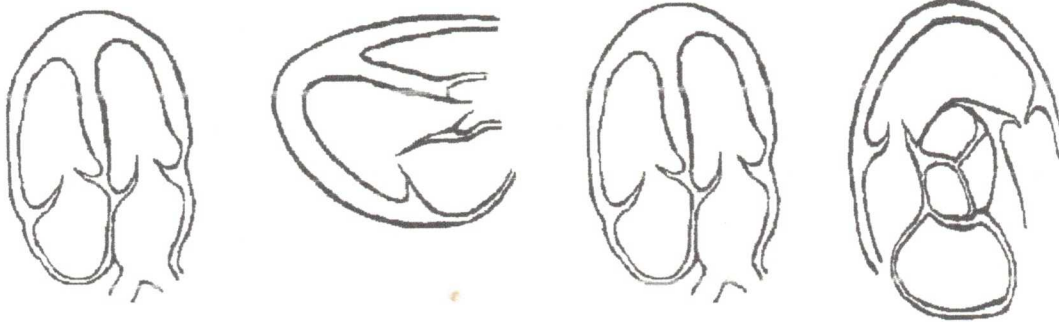

MEASUREMENTS

IVSd	0.9 cm
LVIDd	7.0 cm
LVPWd	1.1 cm
IVSs	1.1 cm
LVIDs	6.0 cm
LVPWs	1.3 cm
EDV(Teich)	256 ml
ESV(Teich)	177 ml
EF(Teich)	31 %
%FS	15 %
SV(Teich)	79 ml
Ao Diam	2.8 cm
LA Diam	3.6 cm
LA/Ao	1.27
MV E Vel	0.75 m/s
MV DecT	227 ms
MV Dec Slope	3.3 m/s ²
MV A Vel	0.76 m/s
MV E/A Ratio	0.98
E'	0.05 m/s
E/E'	15.15
AV Vmax	1.55 m/s
AV maxPG	9.60 mmHg
PV Vmax	1.47 m/s
PV maxPG	8.60 mmHg

Centre 1 : SCO 210, Sector 117, Airport Road, TDI Mohali
Print Date: 1/28/2025

Centre 2 : Bungalow # 120, Phase 3B-1, Mohali, Punjab

APPOINTMENT **+91- 9478082657**   olivediagnostic@gmail.com

  www.olivediagnostics.com

Dr. Amit Gupta

MD (Med), DM (Cardio), FESC
Reg. No. PMC 39963
Senior Interventional Cardiologist

Former Consultant - Max Hospital, Mohali
Visiting Consultant - Fortis Hospital, Mohali



Dr. Suchita Gupta

M.B.B.S., MD
Reg No. PMC 39984
Family Physician / Pathologist

Former Consultant - Apollo Hospital, Ludhiana
Mukat Hospital, IVY Hospital, Mohali

OLIVE HEART CARE CENTRE

Name **GURPREET SINGH**
Age
Sex **Male**

Date **28/01/2025**
Patient Id **280125Y**
Dr Amit Gupta

Image 1

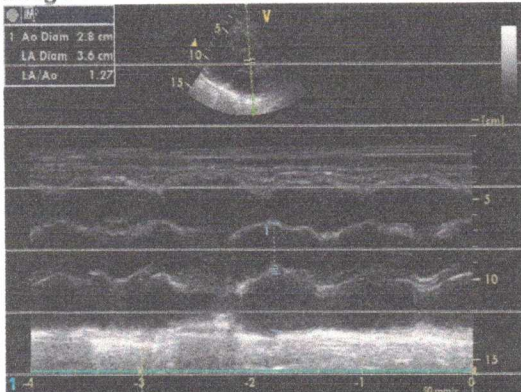

Image 2



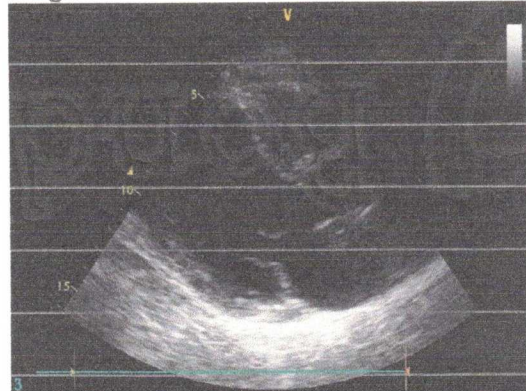

Image 3

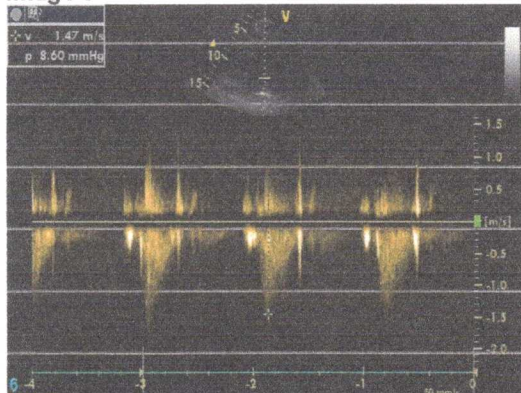

Image 4

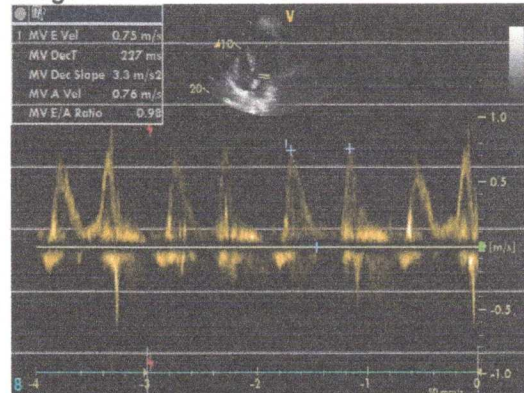

Image 5

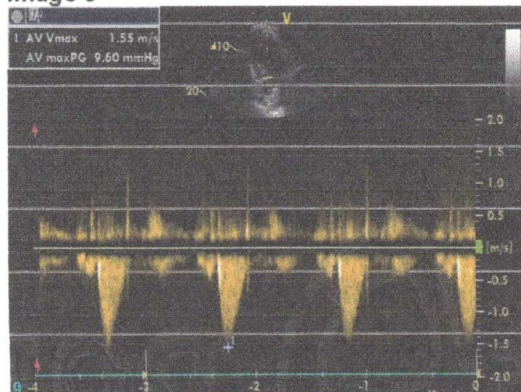

Image 6



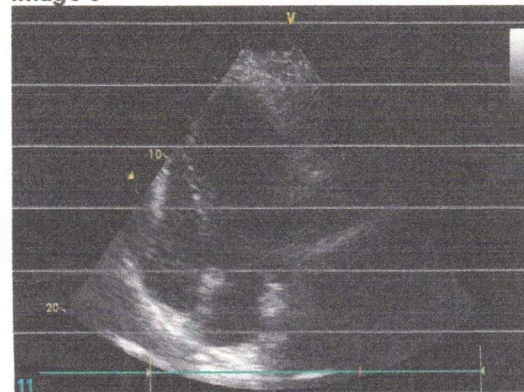

Centre 1 : SCO 210, Sector 117, Airport Road, TDI Mohali

Centre 2 : Bungalow # 120, Phase 3B-1, Mohali, Punjab
Print Date: 1/28/2025

APPOINTMENT

+91- 9478082657



olivediagnostic@gmail.com



www.olivediagnostics.com

Dr. Amit Gupta

MD (Med), DM (Cardio), FESC
Reg. No. PMC 39963
Senior Interventional Cardiologist

Former Consultant - Max Hospital, Mohali
Visiting Consultant - Fortis Hospital, Mohali



Dr. Suchita Gupta

M.B.B.S., MD
Reg No. PMC 39984
Family Physician / Pathologist

Former Consultant - Apollo Hospital, Ludhiana
Mukat Hospital, IVY Hospital, Mohali

17873 : Mr. GURPREET SINGH SAINI (47Y, Male) - 9417613417

Date : 04-Jan-2025

BP 115 / 76 mmHg Pulse 76 bpm Weight 86 kg SPO2 99 %

Complaints: SYMPTOMATICALLY BETTER

Diagnosis: HTN, CAD /POST PTCA + 3 DES (2021 AUSTRALIA), ECG(24.10.24)- LBBB/QRSD 160/PR 151, ECHO(24.10.24) - RWMA LAD TX/DILATED LV/DD1/EF 25-30%, ADV - CORONARY ANGIOGRAPHY, INCIPIENT LVF

Rx



Medicine	Dosage	Timing - Freq. - Duration
1) CARCA 6.25MG TABLET Composition : Carvedilol 6.25MG Timing : 1 - After Food	1 - 0 - 1	After Food - Daily - 2 months
2) SEMITOR PLUS LS TABLET Composition : Spironolactone (25mg) + Torasemide (10mg) Timing : 1 - After Food	1/2 - 0 - 0	After Food - Daily - 2 months
3) VALENTAS 200 MG TABLET Composition : Sacubitril 97 MG + Valsartan 103 MG Timing : 1 - After Food	1 - 0 - 1	After Food - Daily - 2 months
4) ANGISPAN TR 2.6 MG TABLET Composition : Glyceryl trinitrate 2.6 MG Timing : 1 - After Food Note : 9.00 AM- 5.00 PM	1 - 0 - 1	After Food - Daily - 2 months
5) GLUXIT 10 MG TABLET Composition : Dapagliflozin 10mg Timing : 1 - After Food	1 - 0 - 0	After Food - Daily - 2 months
6) LIPICURE GOLD 40 MG TABLET Composition : Aspirin 75 mg + Clopidogrel 75 mg + Atorvastatin 40 mg Timing : 1 - After Food	0 - 0 - 1	After Food - Daily - 2 months

Test Required:

Next Appointment: 04-Mar-2025

7) T. Amlong 2.5mg BD

Dr. Amit Gupta

Bp - 113/74 mmHg

Pulse - 74 bpm

SpO2 - 96%



Dr. Amit Gupta

MD (Med), DM (Cardio), FESC
Reg. No. PMC 39963
Senior Interventional Cardiologist

Former Consultant - Max Hospital, Mohali
Visiting Consultant - Fortis Hospital, Mohali



Dr. Suchita Gupta

M.B.B.S., MD
Reg No. PMC 39984
Family Physician / Pathologist

Former Consultant - Apollo Hospital, Ludhiana
Mukat Hospital, IVY Hospital, Mohali

17873 : Mr. GURPREET SINGH SAINI (47Y, Male) - 9417613417

Date : 05-Dec-2024

BP 133 / 79 mmHg Pulse 72 bpm SPO2 98 %

Complaints: SYMPTOMATICALLY BETTER

Diagnosis: HTN, CAD /POST PTCA + 3 DES (2021 AUSTRALIA) , ECG(24.10.24)- LBBB/QRSD 160/PR 151 , ECHO(24.10.24) - RWMA LAD TX/DILATED LV/DD1/EF 25-30% , ADV - CORONARY ANGIOGRAPHY , INCIPIENT LVF

Rx

Medicine	Dosage	Timing - Freq. - Duration
1) CONTINUE TICAGRELOR 90 BD/ASPIRIN 100/		-- 1 month
2) CARCA 6.25MG TABLET Composition : Carvedilol 6.25MG Timing : 1 - After Food	1 - 0 - 1/2	After Food - Daily - 1 month
3) IVAPACE 5MG TABLET Composition : Ivabradine 5MG Timing : 1 - After Food	1/2 - 0 - 0	After Food - Daily - 1 month
4) SEMITOR PLUS LS TABLET Composition : Spironolactone (25mg) + Torasemide (10mg) Timing : 1 - After Food	1/2 - 0 - 0	After Food - Daily - 1 month
5) VALENTAS 200 MG TABLET Composition : Sacubitril 97 MG + Valsartan 103 MG Timing : 1 - After Food	1 - 0 - 1	After Food - Daily - 1 month
6) ANGISPAN TR 2.6 MG TABLET Composition : Glyceryl trinitrate 2.6 MG Timing : 1 - After Food Note : 9.00 AM- 5.00 PM	1 - 0 - 1	After Food - Daily - 1 month
7) GLUXIT 10 MG TABLET Composition : Dapagliflozin 10mg Timing : 1 - After Food	1 - 0 - 0	After Food - Daily - 1 month
8) LIPIGO 40 MG TABLET Composition : ROSUVASTATIN 40 MG Timing : 1 - After Food	0 - 0 - 1	After Food - Daily - 1 month

Test Required:

Next Appointment: 05-Jan-2025

N1 pro BNP

RA / Na+ / K+

[Signature]

Dr. Amit Gupta

88 37 88 46 56

Centre 1 : SCO 210, Sector 117, Airport Road, TDI Mohali

Centre 2 : Bungalow # 120, Phase 3B-1, Mohali, Punjab

APPOINTMENT +91- 9478082657



olivediagnostic@gmail.com



www.olivediagnostics.com

Dr. Amit Gupta

MD (Med), DM (Cardio), FESC
Reg No. PMC 39963
Senior Interventional Cardiologist

Former Consultant - Max Hospital, Mohali
Visiting Consultant - Fortis Hospital, Mohali



Dr. Suchita Gupta

M.B.B.S., MD
Reg No. PMC 39984
Family Physician / Pathologist

Former Consultant - Apollo Hospital, Ludhiana
Mukat Hospital, IVY Hospital, Mohali

17873 : Mr. GURPREET SINGH SAINI (47Y, Male) - 9417613417

Date : 09-Nov-2024

BP 106 / 68 mmHg Pulse 74 bpm Weight 85 kg SPO2 98 %

Complaints: SYMPTOMATICALLY BETTER

Diagnosis: HTN, CAD /POST PTCA + 3 DES (2021 AUSTRALIA), ECG(24.10.24)- LBBB/QRSD 160/PR 151, ECHO(24.10.24) - RWMA LAD TX/DILATED LV/DD1/EF 25-30%, ADV - CORONARY ANGIOGRAPHY, INCIPENT LVF

Rx

Medicine	Dosage	Timing - Freq. - Duration
1) CONTINUE TICAGRELOR 90 BD/ASPIRIN 100/ATORVASTATIN 80 OD		- - 20 days
2) CARCA 3.125MG TABLET Composition : Carvedilol 3.125 MG Timing : 1 - After Food	1 - 0 - 1	After Food - Daily - 20 days
3) IVAPACE 5MG TABLET Composition : Ivabradine 5MG Timing : 1 - After Food	1/2 - 0 - 1/2	After Food - Daily - 20 days
4) SEMITOR PLUS LS TABLET Composition : Spironolactone (25mg) + Torasemide (10mg) Timing : 1 - After Food	1/2 - 0 - 0	After Food - Daily - 20 days
5) VALENTAS 200 MG TABLET Composition : Sacubitril 97 MG + Valsartan 103 MG Timing : 1 - After Food	1 - 0 - 1	After Food - Daily - 20 days
6) ANGISPAN TR 2.6 MG TABLET Composition : Glyceryl trinitrate 2.6 MG Timing : 1 - After Food Note : 9.00 AM- 5.00 PM	1 - 0 - 1	After Food - Daily - 20 days

Advice: 6 MIN WALK TEST

Test Required:

Next Appointment: 29-Nov-2024

05/12/24

BP → 133 / 79 mmHg

Pulse → 72 bpm

SPO2 → 98 %

Wt → 88 kg

Dr. Amit Gupta

Dr. Amit Gupta

Dr. Amit Gupta

MD (Med), DM (Cardio), FESC
Reg No. PMC 39963
Senior Interventional Cardiologist

Former Consultant - Max Hospital, Mohali
Visiting Consultant - Fortis Hospital, Mohali



Dr. Suchita Gupta

M.B.B.S., MD
Reg No. PMC 39984
Family Physician / Pathologist

Former Consultant - Apollo Hospital, Ludhiana
Mukat Hospital, IVY Hospital, Mohali

17873 : Mr. GURPREET SINGH SAINI (47Y, Male) - 9417613417

Date : 30-Oct-2024

BP 140 / 73 mmHg Pulse 58 bpm Weight 85 kg SPO2 98 %

Notes: NT PRO BNP 847

Complaints: SYMPTOMATICALLY BETTER

Diagnosis: HTN, CAD /POST PTCA + 3 DES (2021 AUSTRALIA), ECG(24.10.24)- LBBB/QRSD 160/PR 151, ECHO(24.10.24) - RWMA LAD TX/DILATED LV/DD1/EF 25-30%, ADV - CORONARY ANGIOGRAPHY, INCIPIENT LVF

Rx

Medicine	Dosage	Timing - Freq. - Duration
1) CONTINUE TICAGRELOR 90 BD/ASPIRIN 100/ATORVASTATIN 80 OD		-- 15 days
2) CARCA 3.125MG TABLET Composition : Carvedilol 3.125 MG Timing : 1 - After Food	1 - 0 - 1	After Food - Daily - 15 days
3) IVAPACE 5MG TABLET Composition : Ivabradine 5MG Timing : 1 - After Food	1/2 - 0 - 1/2	After Food - Daily - 15 days
4) SEMITOR PLUS LS TABLET Composition : Spironolactone (25mg) + Torasemide (10mg) Timing : 1 - After Food	1/2 - 0 - 0	After Food - Daily - 15 days
5) REFSAV 100 MG TABLET Composition : Sacubitril (49mg) + Valsartan (51mg) Timing : 1 - After Food	1 - 0 - 1	After Food - Daily - 15 days
6) AMLONG 5 MG TABLET Composition : Amlodipine 5 mg Timing : 1 - After Food	1 - 0 - 0	After Food - Daily - 15 days
7) GTN SORBITRATE 2.6MG Composition : Glyceryl trinitrate 2.6 MG Timing : 1 - After Food Note : 9.00 AM-5.00 PM	1 - 0 - 1	After Food - Daily - 15 days

Advice: AVOID EXERTIONAL ACTIVITY/ AVOID AIR TRAVEL FOR 15 -30 DAYS

Test Required:

Next Appointment: 14-Nov-2024

8) Dapagliflozin 10mg or after breakfast

2-11-24

BP 106/68

HR 74

SPO2 98%

WT 85 kg

Dr. Amit Gupta

Dr. Amit Gupta

MD (Med), DM (Cardio), FESC
Reg No. PMC 39963
Senior Interventional Cardiologist

Former Consultant - Max Hospital, Mohali
Visiting Consultant - Fortis Hospital, Mohali



Dr. Suchita Gupta

M.B.B.S., MD
Reg No. PMC 39984
Family Physician / Pathologist

Former Consultant - Apollo Hospital, Ludhiana
Mukat Hospital, IVY Hospital, Mohali

17873 : Mr. GURPREET SINGH SAINI (47Y, Male) - 9417613417

Date : 24-Oct-2024

BP 169 / 93 mmHg Pulse 104 bpm Weight 86 kg SPO2 98 %

Notes: TICAFLU 90 BD/RAMISTAR 2.5/ ASPIRIN 100/ PANTOP 40/AVAS 80 /AMLONG 5 OD

Complaints: MILD CHEST DISCOMFORT FROM 7 DAYS, MILD SOB, RELIEVED BY S/L NTG

Diagnosis: HTN, CAD /POST PTCA + 3 DES (2021 AUSTRALIA), ECG(24.10.24)- LBBB/QRSD 160/PR 151, ECHO(24.10.24) - RWMA LAD TX/DILATED LV/DD1/EF 25-30%, ADV - CORONARY ANGIOGRAPHY

Rx

Medicine	Dosage	Timing - Freq. - Duration
1) CONTINUE TICAGRELOR 90 BD/ASPIRIN 100/ATORVASTATIN 80 OD		-- 7 days
2) CARCA 3.125MG TABLET Composition : Carvedilol 3.125 MG Timing : 1 - After Food	1/2 - 0 - 1/2	After Food - Daily - 7 days
3) IVAPACE 5MG TABLET Composition : Ivabradine 5MG Timing : 1 - After Food	1 - 0 - 1/2	After Food - Daily - 7 days
4) SEMITOR PLUS LS TABLET Composition : Spironolactone (25mg) + Torasemide (10mg) Timing : 1 - After Food	1/2 - 0 - 0	After Food - Daily - 7 days
5) REFSAV 50 MG TABLET Composition : Sacubitril 24MG + Valsartan 26MG Timing : 1 - After Food	1 - 0 - 1	After Food - Daily - 7 days
6) AMLONG 5 MG TABLET Composition : Amlodipine 5 mg Timing : 1 - After Food	1 - 0 - 0	After Food - Daily - 7 days

Advice: STOP RAMIPRIL

Test Required: TROPONIN 1 QUANTITATIVE, NT PRO BNP(QUANTITATIVE), CK-MB
LPA/HOMOCYSTEINE/CRP/ROUTINE/HBA1C

Next Appointment: 31-Oct-2024

ATN Sorbital 2.6mg (8.00AM - 4.00AM)

30/10/24

BP - 140/73

Pulse - 58

SpO2 - 98%

wt - 85 kg

Dr. Amit Gupta

Dr. Amit Gupta

MD (Med), DM (Cardio), FESC
Reg No. PMC 39963
Senior Interventional Cardiologist

Former Consultant - Max Hospital, Mohali
Visiting Consultant - Fortis Hospital, Mohali



Dr. Suchita Gupta

M.B.B.S., MD
Reg No. PMC 39984
Family Physician / Pathologist

Former Consultant - Apollo Hospital, Ludhiana
Mukat Hospital, IVY Hospital, Mohali

COLOR DOPPLER ECHOCARDIOGRAPHY

NAME: Gurpreet Singh

AGE/Sex: 47/M

ID No: 241024A

REFERRING DIAGNOSIS :

DATE: 24.10.24

2-D imaging in PLAX, SAX and Apical views revealed dilated LV with severely hypokinetic/akinetic mid-distal LAD tx(Thinning present) .RV normal in size with adequate contraction. Mitral valve is normal. No evidence of Mitral valve prolapse is seen. Aortic valve has three cusps and its opening is not restricted. Pulmonary valve is normal. Interatrial and interventricular septum are intact. No chamber hypertrophy. No intracardiac mass or thrombus is seen. No pericardial pathology is observed. Estimated LV ejection fraction is approximately 25-30%.

FINAL DIAGNOSIS :

LV dilated

RWMA as described. LVEF=25-30%

No significant regurgitation

Diastolic dysfunction Grade 1

No Clot ,Vegetation ,Pericardial effusion

Dr Amit Gupta
MD,DM (Cardiology)
Olive Heart Care Centre
Mohali

Patient Information

ID:	241024A		
Name:	GURPREET SINGH	Age:	47
Sex:	M		

Measurements

2D

Ao/LA			
Ao Dm	2.91 cm	LA Dm	3.03 cm
LA Vol(Diam)			LA/Ao
LA Dm ant-post			1.04

M

Teichholz (M)			
IVSd	0.91 cm	LVIDd	7.04 cm
IVSs	1.07 cm	LVIDs	6.13 cm
EDV	258.73 cm³	ESV	189.26 cm³
E	26.85 %	FS	12.88 %
		LVPWd	1.01 cm
		LVPWs	1.17 cm
		SV	69.46 cm³
		LV Mass-c	308.78 g

Doppler

TDI			
MV E Vel.	89.04 cm/s	Sep E'	6.79 cm/s
Sep S'	5.13 cm/s	E'/A'(S)	0.65
		Sep A'	10.40 cm/s
		MV E/E'(S)	13.11
Aortic Valve			
AV Vmax	145.56 cm/s	AV PGmax	8.48 mmHg
Pulmonary Valve			
PV Vmax	132.19 cm/s	PV PGmax	6.99 mmHg
Mitral Valve			
MV E Vel.	89.04 cm/s	MV A Vel.	115.01 cm/s
MV Dec Time	130.98 ms	MV Dec Slope	6.84 m/s²
		E/A	0.77
		MV PHT	38.15 ms



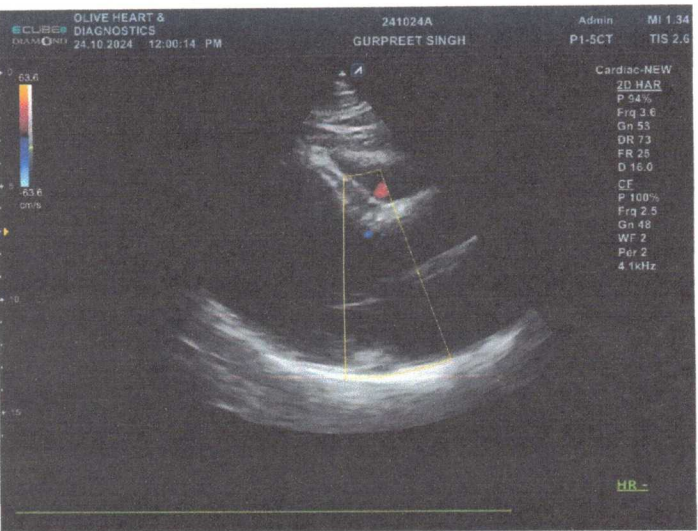

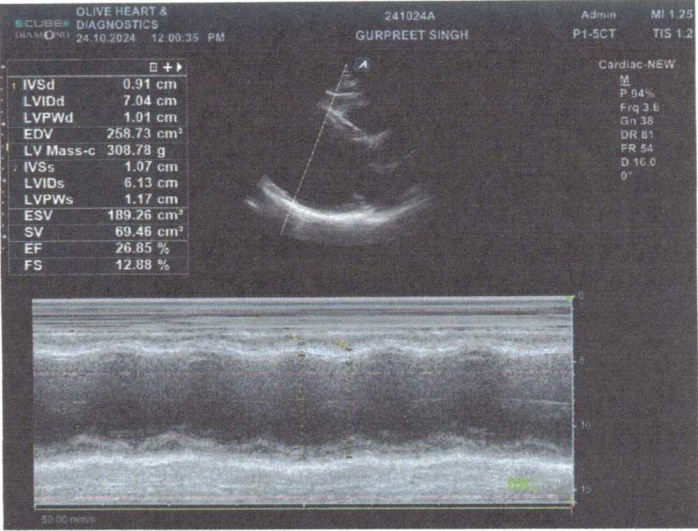

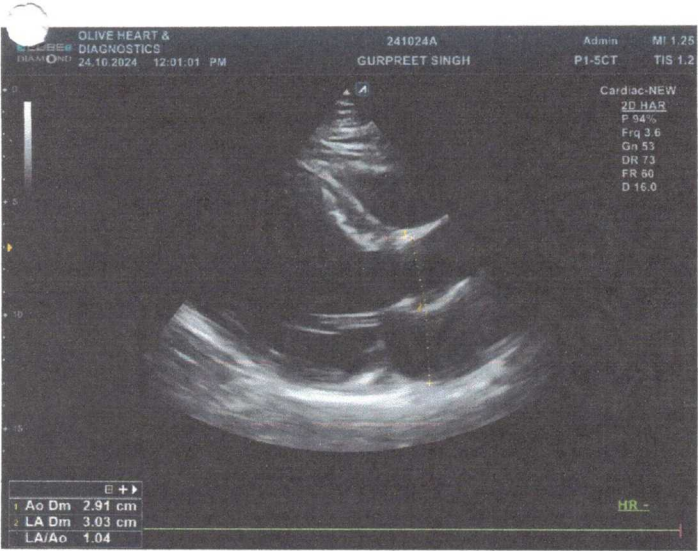

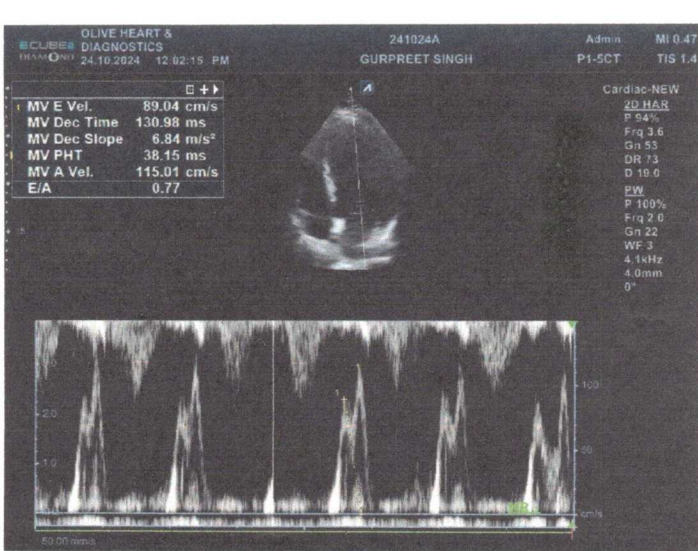

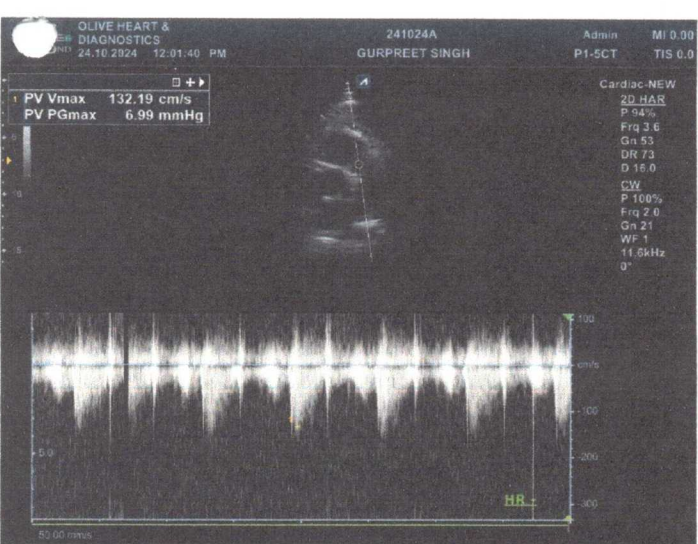

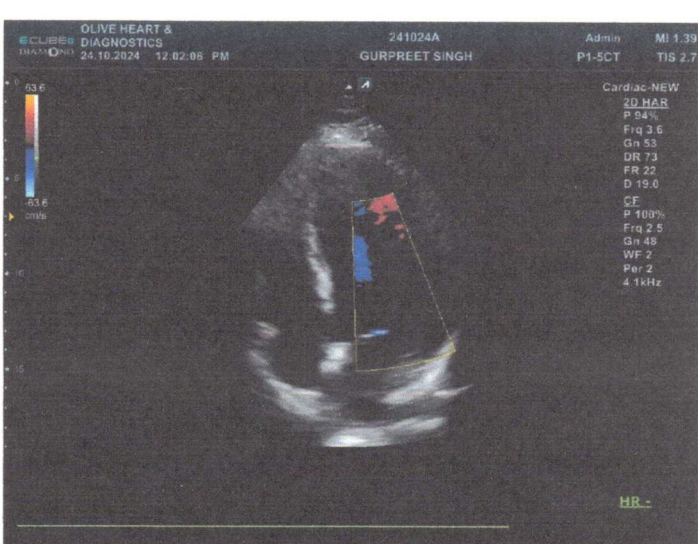

203
GURPREET SINGH
Male 47 Years

2024-10-24 11:33:47

HR	: 90	bpm
P	: 104	ms
PR	: 151	ms
QRS	: 160	ms
QT/QTc	: 396/485	ms
P/QRS/T	: 34/22/163	
RV5/SV1	: 0.476/2.21	mV
RV5+SV1	: 2.693	mV
RV6/SV2	: 1.036/2.21	mV

Diagnosis Information:
Sinus Rhythm
Complete Left Bundle Branch Block

Report Confirmed by:



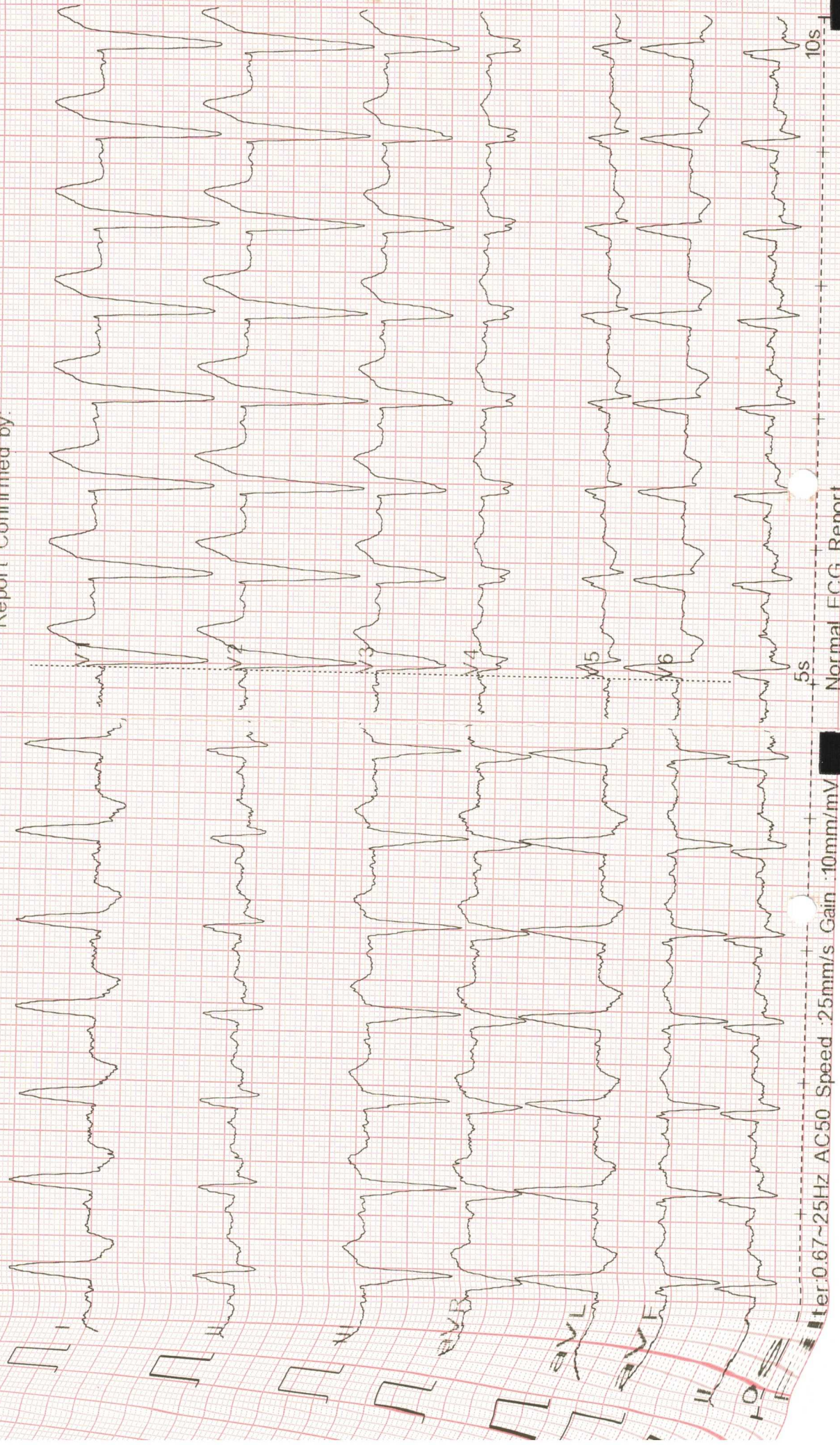

Filter: 0.67~25Hz AC50 Speed: 25mm/s Gain: 10mm/mV

5s
Normal ECG Report